









What is the best diagnosis?

- A. Keloid
- B. Sclerotic fibroma
- C. Erythema gyratum repens
- D. Scleromyxedema
- E. Morphea
- F. Morpheaform basal cell carcinoma

Sclerotic Fibroma

Pearls



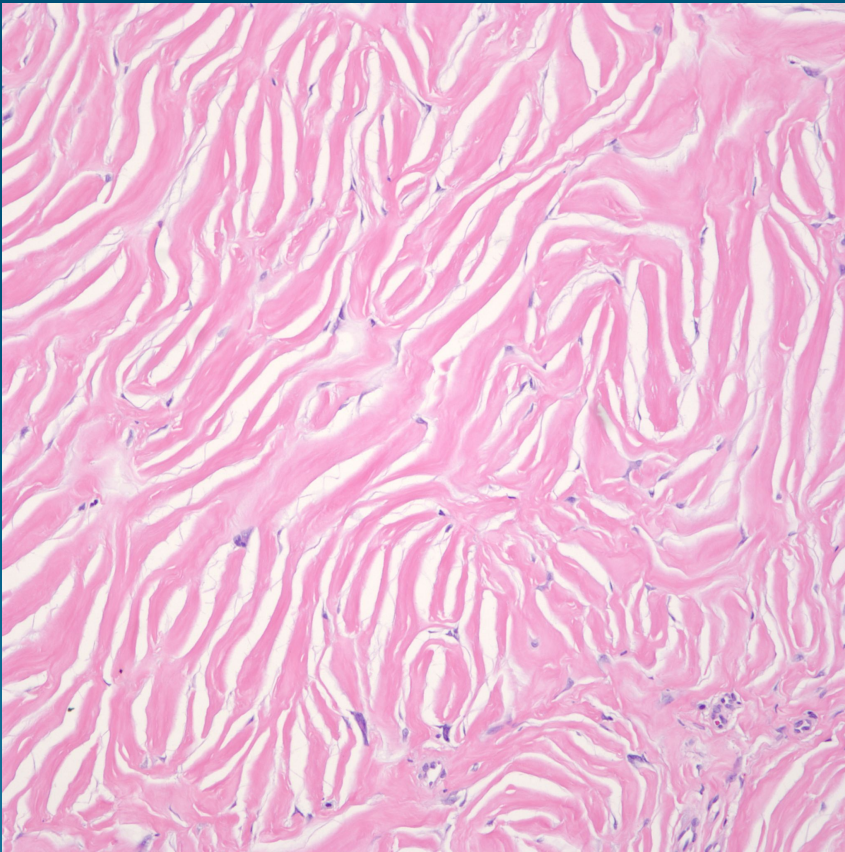

- Circumscribed nodule in dermis with characteristic fenestrations in the sclerotic collagen
- May occur in association with other dermal proliferations including dermatofibroma
- Most are sporadic but rare cases associated with Cowden's syndrome